

Long-term complications of prone position ventilation with relevance for acute and postacute rehabilitation: a systematic review of the literature

Nancy ELMER 1, 2 *, Anett REIBHAUER 1, 2, Katharina BREHM 1, 2, Clarissa VOCKEROTH 1, 2, Max E. LIEBL 1, 2

¹Department of Physical Medicine, Charité – Universitätsmedizin Berlin, Free University of Berlin, Berlin, Germany; ²Humboldt University of Berlin, Berlin, Germany

*Corresponding author: Nancy Elmer, Department of Physical Medicine, Charité – Universitätsmedizin Berlin, Free University of Berlin, Charitéplatz 1, 10117 Berlin, Germany. E-mail: nancy.elmer@charite.de

This is an open access article distributed under the terms of the Creative Commons CC BY-NC-ND license which allows users to copy and distribute the manuscript, as long as this is not done for commercial purposes and further does not permit distribution of the manuscript if it is changed or edited in any way, and as long as the user gives appropriate credits to the original author(s) and the source (with a link to the formal publication through the relevant DOI) and provides a link to the license. Full details on the CC BY-NC-ND 4.0 are available at https://creativecommons.org/licenses/by-nc-nd/4.0/.

ABSTRACT

INTRODUCTION: Prone positioning ventilation (PPV) is an effective treatment for patients with moderate to severe acute respiratory distress syndrome (ARDS). Despite the benefits of PPV, different kinds of short and long-term consequences have been noted. This review summarizes long-term complications of PPV that impact treatment strategies and outcomes in acute and postacute rehabilitation.

Ing-term complications of PPV that impact treatment strategies and outcomes in acute and postacute rehabilitation. EVIDENCE ACQUISITION: PubMed/Medline, Cochrane Library, Cochrane COVID-19 Study Register databases and the Google Scholar search engine were systematically searched for studies investigating long-term complications of PPV. The final search date for all sources/ databases was January 31, 2022. For our methodological appraisal, we conducted a systematic review of articles without any restrictions on types of articles or publication dates. Only articles published in English and available as full texts were eligible for inclusion. After the screening process, data of interest were extracted from eligible sources: PPV sequelae and conclusions (*i.e.* possible effects on the course of rehabilitation and therapy strategies).

EVIDENCE SYNTHESIS: A total of 59 studies are included in this review. Long-term consequences are mainly pressure ulcers and nerve lesions that exist after discharge from the Intensive Care Unit (ICU). Publications rarely recommend treatment strategies for long-term complications after PPV. Due to the quality of the included studies, no robust conclusions as to effective strategies can be drawn.

CONCLUSIONS: Further high-quality research is required, considering the different long-term complications after PPV and their impact on rehabilitation in order to draw conclusions about viable physical therapies. Crucially, however, prone positioning (PP) sequelae pose new challenges to physicians and therapists in acute and postacute rehabilitation medicine as well as follow-up care.

(*Cite this article as:* Elmer N, Reißhauer A, Brehm K, Vockeroth C, Liebl ME. Long-term complications of prone position ventilation with relevance for acute and postacute rehabilitation: a systematic review of the literature. Eur J Phys Rehabil Med 2023;59:111-21. DOI: 10.23736/S1973-9087.22.07529-3)

KEY WORDS: COVID-19; Respiratory distress syndrome; Critical illness; Prone position; Follow-up studies.

Introduction

The Proning Severe ARDS Patients (PROSEVA) Trial from 2013 has established prone positioning (PP) as a recommended treatment to help improve respiratory function and oxygenation in critically ill patients with acute respiratory distress syndrome (ARDS) by showing a survival benefit.^{1, 2} First recognized in the 1960s, ARDS is caused by diffuse lung damage and manifests by acute, severe shortness of breath, hypoxemia and bilateral diffuse pulmonary infiltrates; it leads to respiratory failure.^{3, 4} As it is widely known by now, an infection with SARS-CoV-2

affects the respiratory system, frequently causing ARDS, which can require extended periods of invasive mechanical ventilation.⁵ As a consequence, implementation of the PP recommendation in ARDS has increased significantly during the COVID-19 pandemic.² At the same time, there has been an increased number of reports of adverse events and complications associated with prone positioning ventilation (PPV).6 Specifically, PPV sequelae have been posing new challenges to physicians and therapists in acute and postacute rehabilitation medicine as well as follow-up care.⁷ An effective breathing support strategy is crucial in treating both COVID-19 ARDS and typical ARDS caused by other pathogens.^{8, 9} PPV is an effective treatment for patients with moderate to severe ARDS which can improve oxygenation and reduce mortality.⁸ PP has been used since the 1970s to treat severe hypoxemia in patients with ARDS because of its effectiveness in improving gas exchange. Compared with the supine position (SP), placing patients in PP effects a more even tidal volume distribution through improved ventilation of dorsobasal parts of the lungs.¹⁰ PPV appears to be also beneficial in COVID-19-related ARDS.11 While PPV is used in only about 16% of patients with typical ARDS, its use in COVID-19-related ARDS has been more pervasive and has been shown to be successful earlier in the course of ARDS, with a suggested duration of use for more than 12 hours per day.^{12, 13} In the treatment of severe COVID-19 patients, PP has also been applied in awake patients receiving high flow oxygen therapy, especially in patients with moderate ARDS, for an improvement in the mismatch of ventilation-perfusion and for opening the atelectatic lungs by adequate sputum drainage.^{11, 14} Despite the benefits of PPV, different kinds of sequelae have been noted, which can be directly attributed to prone ventilation sessions.¹⁵⁻¹⁷ Some side effect risks seem to correlate with the number of days under mechanical ventilation and the daily duration of PP.17 The sheer number of critical COVID-19 cases during the pandemic has resulted in an increase in ARDS patients being treated in PP, and thus an increase in patients presenting with different kinds of PP sequelae in acute and postacute rehabilitation.¹⁸ A growing number of papers capture typical consequences of PPV. In addition, several reviews offer synopses of these PPV sequelae.^{19, 20} However, from an acute and postacute rehabilitation medicine perspective these numerous studies with their disparate scopes and perspectives make it difficult to gain a focused understanding of the sequelae that affect follow-up care. It is crucial to understand how PPV sequelae impact treatment strategies and outcomes in acute rehabilitation and follow-up

care. With a view to helping elicit prompter and more specific responses to these challenges in follow-up care, this review aimed to provide an overview of publications on PPV in ARDS, with a focus on their long-term sequelae.²¹ In a second step, we aggregate the findings on each sequela with an identified relevance for follow-up care across all publications.

Evidence acquisition

Study design

The literature search was performed based on the Preferred Reporting Items for Systematic Reviews.²²

Information sources

We relied on the following sources to identify pertinent publications: 1) database search (performed on the 31 January 2022) – PubMed, Cochrane Library, Cochrane CO-VID-19 Study Register; 2) screening of references from included articles; and 3) search on the internet (*via* Google Scholar) to identify potential sources in the grey literature.

Search strategy

The systematic database search and article selection were performed by two independent investigators, blinded to each other. We followed three search strategies to identify pertinent publications, with a final search date of January 31, 2022. The search strategy was developed by combining search terms related to the intervention ("prone position" OR "prone" AND "position") and the key words related to PP effects ("complication" OR "side effects" OR "sequelae") and related to the cause of PPV ("ARDS" OR "acute respiratory distress syndrome"). The detailed search strategy is reported in Table I.

Data collection process and data items

The data items of interest were extracted by two reviewers. The results were double-checked and completed by one other author. From each individual study, the following information was extracted: study design, patient characteristics (sample size), ventilation position, PP sequelae and the conclusions of the authors. Only outcomes of PP sequelae relevant for acute and postacute rehabilitation were included in the data extraction form. Other outcome measures, which do not influence follow-up rehabilitation, were displayed, yet disregarded in the aggregated analysis.

TABLE I.—Search strategy.					
Database	Search strategy				
Medline (PubMed)	"Prone position" OR "prone" AND "position" AND "complication" OR "side effects" OR "sequelae" AND "ARDS" OR "acute respiratory distress syndrome" AND "humans"				
Cochrane Library	"Pron*" AND "complicat*" OR "side effect" OR "sequelae" AND "ARDS" OR "acute respiratory distress syndrome" in Title Abstract Keyword – in Trials (word variations have been searched)				
Cochrane COVID-19 Study Register	"Pron*" AND "complication" OR "side effect" OR "sequelae" AND "ARDS" OR "acute respiratory distress syndrome" in Select All (word variations have been searched)				
Google Scholar	"Prone position" OR "prone" AND "position" AND "complication" OR "side effects" OR "sequelae" AND "ARDS" OR "acute respiratory distress syndrome"				

Eligibility criteria

Studies were included in this review if they met the following inclusion criteria: 1) type of participants – articles dealing with PP in patients suffering from ARDS (>18 years old); 2) type of intervention – studies investigating prone positioning-associated sequelae; 3) type of outcome – articles including data from prone positioning-associated sequelae that impact treatment strategies and prognoses/ outcomes in acute and postacute rehabilitation, and followup care (ulcers and wounds, nerve injuries, edema, healthrelated quality of life); and 4) type of study design – no restrictions on the type of article were imposed. We included all relevant articles from reports of single cases to prospective randomized trials. We applied no publication date constraints. Studies had to be published in English language.

Exclusion criteria

Excluding criteria were: 1) additional diagnoses – articles investigating other diagnoses besides ARDS in PPV; 2) pregnancy – articles on ARDS in pregnant patients; 3) pediatric – articles on ARDS in pediatric patients; and 4) type of outcome – articles were excluded if they focused only on short-term effects that did not persist after discharge from ICU, such as improvement of respiratory and oxygenation parameters, physiological effects, selective intubation, displaced intravenous accesses, endotracheal tube obstruction, tracheal tube displacement, bleeding, and mortality outcome.

Screening process

After excluding duplicates, titles and abstracts of the remaining publications were screened to identify relevant studies. The searches were carried out in titles, abstracts and key terms without restrictions regarding publication dates. For both, studies considered relevant and cases of doubt, full paper copies were retrieved to check their eligibility. If the full text was not available, the study was excluded.

Evidence synthesis

Study selection

Two reviewers (C.V., N.E.) independently reviewed the records identified in the search and assessed the full

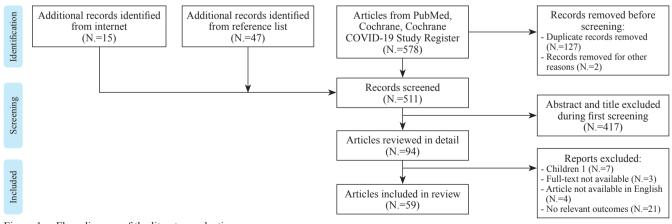



texts. The database search resulted in a total of 449 hits after removal of duplicates (27) and animal studies (2). A further 62 articles were obtained by screening reference lists and a grey literature search (Figure 1). Of these 511 articles, 417 (81.6%) were excluded during the screening of titles and abstracts. The remaining 94 articles were screened in full text for inclusion criteria. Of these, a further 35 (37.2% of articles screened in full) were excluded (7 pediatric articles, 3 articles not available in full text, 4 not available in English, 21 articles without relevant PP outcomes). Table I provides a systematic overview of all included articles and the side effects of PP they discuss.

Study characteristics

Supplementary Digital Material 1 (Supplementary Table I)^{2, 6, 15-17, 21, 23-75} lists the characteristics of all reviewed studies in detail (reference, study design, sample size, PPV associated sequelae, and conclusion of the article).

PPV complications

While the reviewed studies (Supplementary Digital Material 1: Supplementary Table I², 6, 15-17, 21, 23-75) address PP sequelae in ARDS patients, almost all of them (especially case reports) are limited to individual outcomes and their impacts. This review aimed to focus on long-term consequences of PPV (persisting after discharge from ICU and beyond) and discuss potential treatment options that follow. To this end, publications were evaluated with a focus on the findings they provide on the individual PP sequelae.

Pressure sores/pressure injury

PS are defined as damaged skin and tissue due to pressureinduced ischemia.⁷⁶ In 2016, the National Pressure Injury Advisory Panel published the Revised NPUAP Pressure Injury Staging System which categorizes pressure injuries (PI) in 4 stages.⁷⁷ Stage 1 is described as an intact skin with a localized non-blanchable erythema; attention must be paid in patients with darkly pigmented skin. In stage 2, the skin shows loss of partial thickness with exposed dermis. In stage 3, because of full-thickness skin loss, adipose tissue is visible in the ulcer, the granulation tissue and the epibole.77 PIs in which a full-thickness tissue damage can be seen, and fascia, muscle, tendon, ligament, cartilage, or bone is exposed or directly palpable in the ulcer, are categorized as Stage 4 pressure injuries.77 Locations differ depending on patient positioning but skin over bony protrusions is particularly affected.⁷⁶ As PP puts anterior body parts in contact with the surface, it seems logical that the incidence of PS involving the face, the abdomen and the anterior part of the thorax is higher in patients in PP than in SP. This conjecture was confirmed by Girard R. et al.: at ICU discharge, 41 out of 223 patients that had been treated in PP had facial PS and 14 out of 219 showed PS involving the anterior part of the thorax, whilst in the SP group, the number was only 3 out of 216 and 2 out 216.39 Also, the appearance of PS on ears,44 eyelids,44 cheekbones,15,44 chin,15,36,44 scapular waist^{29, 44} thorax^{15, 36, 40} abdomen,^{36, 51, 64} genitals,^{44, 46} trochanter,¹⁵ and other sites^{37, 39} were described in various studies. Some only mentioned stages of recorded PS but not location.^{2, 24, 29, 53, 55} Risk factors for the development of PS in ICU patients are: age, emergency admission, use of norepinephrine, cardiovascular comorbidity, respiratory comorbidity, Sequential Organ Failure Assessment Score (SOFA), length of stay in the ICU, duration of invasive ventilation, winter ICU admission and immobilization.² In their multicenter retrospective cohort study, L'Her et al. found that the occurrence of clinically significant PS (stage 3 or 4) was directly related to the required number of PPsessions but not to their duration.53

Nerve injuries (upper/lower extremity)

Nerve injuries are uncommon following prone positioning. Yet, in the two months of SARS-CoV-2 peak pandemic in northern Italy, 7 cases of compression injuries across 135 patients who underwent PPV were observed.²⁶ All of the 7 patients were male. Prevalence of the condition among patients with SARS-CoV-2 discharged from ICU thus amounted to about 5%. Several factors may account for such complications.²⁶ SARS-CoV-2 infection in combination with IV in PP seems to increase the risk of developing compression nerve injuries.²⁶ PP procedures require expert skills. Extracare must be taken with arm positioning and motion while patients are prone. Peroneal nerve palsy is the most frequently observed compression neuropathy in lower extremities.⁷⁸ Terlemez et al. observe patients with unilateral peroneal nerve entrapment. External compression of the peroneal nerve, usually followed by anesthesia, prolonged hospitalization, casting, tight bracing, compression wrapping, and pneumatic compression device use, often causes peroneal nerve entrapment.⁷¹

Prone position plexopathy

In a case report from 2002, Goettler *et al.* described two cases of brachial plexopathy after the patients were treated in PP.⁴¹ The first case involved a 34-year-old woman who was treated in PP for 12 hours a day as a part of ARDS treat-

ment.⁴¹ During her stay in the ICU, the patient described numbness and presented weakness in her entire left hand and paresthesias of her radial forearm.⁴¹ Thanks to aggressive physical therapy, she showed a complete recovery of functional activity in the left arm.⁴¹ The superficial location of the upper trunk of the brachial plexus in the supraclavicular area renders it susceptible to compression or traction injuries.⁶⁷

Meralgia paresthetica

Meralgia paresthetica (MP) is caused by compression of the lateral femoris cutaneous nerve (LFCN) in the inguinal ligament region in front of the spina iliaca anterior superior,⁷⁹ resulting in dysesthesia, paresthesia, anesthesia, or hypoesthesia over the region innervated by the LFCN, the anterolateral thigh.⁸⁰ Juhl et al. presented the case of a 57-year-old male who received PPV in ARDS treatment. He was positioned with his forehead and chin on a head rest while two supporting pads were placed under the upper thorax and the hips, leaving the abdomen hanging free, without pressure on the genitalia.45 A third supporting pad was placed under the lower legs.45 From the time of waking up in the intensive care unit and more than six months later, the patient noticed numbress on the lateral side of both thighs (24). A bilateral meralgia paraesthetica was suspected and later confirmed.45 The authors assume MP to be an underdiagnosed condition in patients who receive mechanical ventilation in PP.56, 63, 74

Lower cranial nerves paralysis

Trejo-Gabriel-Galan *et al.* reported on a 48-year-old male who complained about dysphagia after PPV over a period of two days for 18 hours per day.⁷² During a neurological examination the patient presented no movement of the right palate pillar due to right glossopharyngeal/vagus paralysis (IX, X cranial nerves) and atrophy of the right trapezius and sternocleidomastoid.⁷² The authors assume that the cranial nerves IX to XII were damaged in the mandibular retrocondylar-peripharyngeal space due to accidental sliding back of the *U*-shaped soft padding around the face intended to protect it from skin ulcerations or, alternatively, because of neck hyperextension during neck repositioning every 2 hours as per protocol.⁷² Decavel *et al.* assume that mechanical compression linked to PPV therapy appears to be the major factor for lower cranial nerve palsies.³⁵

Edema

Edema is defined as a pathological accumulation of fluid in the interstitium. The etiology is manifold. Edema described in the reviewed studies are facial edema,^{24,44,53,55,58} conjunctival edema (chemosis),⁴⁴ limb edema, and thorax edema.⁵⁵ In addition, Chan *et al.* noted a swelling of the face, eye and knee.²⁹ Again, the locations of these sequelae are coherent with parts of the body exposed to PP-induced increased pressure. According to Chan *et al.*,¹⁵ L'Her *et al.*⁵³ and Mancebo *et al.*,⁵⁵ edema rapidly improves after the patient is turned back to SP.

Health related quality of life

The Short Form-36 Questionnaire (SF-36) combines physical and mental components into its scoring as it relates to vitality, physical functioning, bodily pain, perceptions of health, physical role functioning, emotional role functioning, social role functioning and mental health.81 The score ranges from 0 to 100, with higher scores indicating lower levels of disability. Similarly to SF-36, the Saint George Respiratory Questionnaire (SGRQ) is a health related quality of life questionnaire but specifically designed for patients suffering from pulmonary disease. It covers three domains: symptoms, activity and impact on daily life.32 While the score again ranges from 0 to 100, here it is lower scores that indicate better pulmonary-specific healthrelated quality of life.³² In a 12-month follow-up observational prospective study Chiumello et al. studied which effect the application of PP in patients with ARDS had on health-related quality of life compared to patients treated in supine position (SP). No differences in pulmonary function or health-related quality of life between the PP-group and SP-group could be found. However, ARDS survivors, whether treated in PP or SP, reach significantly lower SF-36 scores at 1 year compared to comparably critically ill patients who did not experience ARDS.32, 34 Davidson et al. reported statistically significant reductions in 7 of 8 SF-36 domains, which were physical functioning, role-physical, bodily pain, general health, vitality, social functioning, and mental health, with a difference in scores ranging from 6 to 24 points per domain.⁴³ These reductions seem to be related to alterations in pulmonary function, impairment of muscle function, and duration of mechanical ventilation.32

Impaired mobility and work ability

Kiekens *et al.* in "'Instant paper from the field' on rehabilitation answers to the COVID-19 emergency" reported several mobility impairments in COVID-19-related ARDS survivors, such as: muscle weakness, critical myopathy (and neuropathy), reduced joint mobility, neck and shoulder pain, difficulty in verticalization, impaired balance and

gait.⁴⁸ Herridge et al. evaluated ARDS survivors 3, 6 and 12 months after their ICU discharge, at each stage submitting patients to a physical examination and a standardized 6-minute walk test with continuous oximetry as well as having them complete the SF-36.82 At the time of discharge from the ICU, patients who survived ARDS were severely wasted and had lost 18% of their base-line body weight. 71% of patients (59 of 83) returned to their base-line weight by one year.⁸² All patients reported poor function, which the authors attributed to the loss of muscle bulk, proximal weakness and fatigue; 12% suffered marked and persistent pain at the sites of insertion of chest tubes; 7% showed entrapment neuropathies; 5% sustained enlargement and immobility of large joints as a result of heterotopic ossification; 4% experienced contractured fingers or frozen shoulders due to immobility during their stay in the ICU.82 Exercise limitations were attributed to global muscle wasting and weakness, foot drop due to entrapment syndromes that began in the ICU, immobility of large joints as a result of heterotopic ossification, and dyspnea.82 12 months after ICU discharge, only 49 percent of the evaluated ARDS survivors had returned to work. Patients who had not returned to work stated the following reasons: persistent fatigue and weakness, poor functional status as a result of foot drop and immobility of large joints, work-related stress, voluntary retirement, and job retraining.82

Ocular complications

Whilst PP is known to improve ventilation-perfusion mismatch, it may also cause or potentiate an array of devastating ocular complications, including ocular injury, exposure keratopathy, conjunctival chemosis, acute angle closure, ischemic optic neuropathy, orbital compartment syndrome and vascular occlusions.83 Some studies describe ocular complications like conjunctival hemorrhage2, 55 and an increase in intraocular pressure (IOP).68 Subconjunctival hemorrhage emerges due to ruptured small blood vessels in the space between episcleral and conjunctiva, resulting in ocular redness but not in visual impairment.84 During PP, direct pressure on orbits can result in trauma which is a possible cause for the development of conjunctival hemorrhage.85 The development of chemosis in patients treated in prone position can be explained on the one hand by gravitational causes of increased hydrostatic pressure and, on the other, by compromised venous return from the ocular structures as a result of positive pressure ventilation escalating positive end expiratory pressure, or of tight endotrachial tube taping.⁸⁶ An IOP between 11 and 21 mmHg is considered normal.87 Saran et al. found a significant increase in IOP in ARDS patients treated in PP.⁶⁸ In two case reports listed in Table I, an increase in intraocular pressure potentially led to acute ischemic optic neuropathy (ION) and thus to loss of vision.^{58, 61} A possible explanation for the development of vision loss in ION could be an increase in IOP that leads to a decline in ocular perfusion pressure – defined as mean arterial pressure (MAP) minus IOP in mmHg – which may ultimately result in insufficient blood supply to the optic nerve.⁸³

Short-term complications during PPV-treatment/adverse events

Numerous short-term PP sequelae appear in the reviewed publications. Vomiting,^{15, 29, 53} nasogastric pump infusion,²⁹ endotracheal tube related complications,² hypoxemia,^{2, 53} transient blood pressure decrease in patients under vasoactive drugs,⁵³ central venous catheter dislodgement,⁵³ selective endotracheal intubation and barotrauma,⁵³ endotracheal extubation,⁵³ sinus drain dislodgement,⁵³ enteral nutrition discontinuation,⁵³ displacement of the respiratory device,⁵³ increase in gastric residue,⁵³ cardiac arrest,⁵⁵ displacement of urinary bladder catheter and nasogastric feeding tube,⁵⁵ kinking of endotracheal tube,⁵⁵ kinking of thoracic drain.⁵⁵ In the lying patient, an intracranial pressure between 10 mmHg and 15 mmHg is physiological.⁸⁸ Guerin *et al.* and L'Her *et al.* both reported a possible transient intracranial pressure increase (ICP) during treatment in PP.^{2, 53}

Discussion

Especially in the last two years, during the COVID-19 pandemic, many articles have focused on sequelae after PPV. Our review confirms that 31 of the 59 included studies have emerged since 2020. Our research has shown that the majority of existing studies addressing long-term complications of PP are case reports (32), with one additional interview and retrospective studies (9). By virtue of their designs, these studies are valuable in demonstrating the relevance, variance and frequency of PP sequelae. However, (given the nature of their data), it is hardly possible to derive any therapeutic standards from them, *i.e.*, to determine the viability/efficacy of therapeutic measures, their (required) frequency, and their importance in the followup of long-term PP complications. This review provides a comprehensive overview of all long-term consequences after PP. PS and nerve lesions are particularly frequently observed. Luchnini et al. also focus on PS and peripheral nerve injuries as long-term complications caused by PPV.²¹ Considering the consequences, the question arises what impact these have on rehabilitation and what knowledge can be gained for follow-up care. PS after PP are particularly common and identified in 33 of the included studies. Specialties caring for COVID-19 survivors having undergone PP should be vigilant in the inspection of face and anterior body skin, as well as in the examination of the upper and lower extremities, to identify and treat potential pressure and nerve injuries. Neurologic symptoms (mainly peripheral nerve lesions) were identified as sequelae in 17 of the included studies. PS treatment consists in suppressing the pressure point on the wound due to mobilization, debridement of necrotic tissue, and secondary wound healing with paraffin gauze dressing or alginate in case of abundant wound exudate.14 PS can be a reservoir for bacteremia and should therefore be managed with care if wound healing is impaired.⁸⁹ Over time, facial PS can be responsible for unsightly scars, hyperpigmentation or keloid scars, and may require additional procedures. Furthermore, their long-term consequences need to be evaluated.29 PS are already important in intensive care treatment but may persist and require continuing care in rehabilitation. Low-grade PS have less serious consequences, and only few patients may need special care or treatment. In the event of PU-related complications, early treatment can contribute to full skin recoverv.^{21, 65} Neurological symptoms (mainly peripheral nerve lesions) are identified in 17 of the included studies. Thus, peripheral nerve injury appears to be a relevant disabling complication of PP. Therapeutic measures should be implemented as early as possible.⁴¹ Compressive neuropathies can be debilitating and achieving maximal healing may be a long process. PP complications should not be underestimated, particularly regarding their long-term effects. Thus, the possibility of a change in health condition caused by prone positioning-related consequences should be included in treatment planning. Early recording of a patient's health condition after PP may be fundamental to assess the need for rehabilitation (according to the International Classification of Functioning, Disability and Health [ICF]). Numerous possible functional disorders can lead to a change in body structures and/or body functions and are a prerequisite for the use of the ICF and assessment for follow-up care.90 Davidson et al. reported statistically significant reductions in 7 of 8 SF-36 domains following PP, which were mainly physical functioning, role-physical, general health, social functioning and mental health.34 This recording of limitations in the sense of the ICF can be particularly useful in determining a need for rehabilitation. Generally, ocular complications do not directly impact acute or postacute rehabilitation. Nevertheless, they may frustrate the discharge from acute hospital, for example due to a need for ophthalmological care. Due to the number and frequency of long-term PP sequelae reported in the reviewed studies, the following points are important in follow-up care:

• in any stage of treatment after PP, a head-to-toe examination by the supervising staff should identify possible sequelae to integrate them into treatment planning;

· providing "feedback" on PP consequences to the treating staff (physicians, therapists, nurses) of the prestation/ICU for improvement of positioning techniques, treatment optimization and prophylaxis (regular training and retraining):

TABLE II.—Learning points for treating PP sequelae.					
PP-sequelae that can already be treated in ICU	PP-Sequelae that may persist and are relevant in follow-up care (rehabilitation)				
Edema.	Pressure sores/pressure injury.				
Pressure sores/pressure injury.	Nerve injuries (upper/lower extremity).				
Nerve injuries (upper/lower extremity).	Plexopathy.				
Ocular complications.	Meralgia paresthetica.				
Lower cranial nerves paralysis.	Lower cranial nerves paralysis.				
	Ocular complications.				
	Health-related quality of life reduction.				
	Impaired mobility and work ability.				
Treatment options	Treatment options				
Early mobilization.	Early mobilization.				
Physical therapies.	Physical therapies.				
Manual lymphatic drainage (e.g., head/face/neck edema).	Manual lymphatic drainage (edema-induced headaches).				
Speech and swallowing therapy.	Compression bandaging.				
Nutritional counseling.	Falls prophylaxis (e.g. vision loss, nerve lesion).				
	Speech and swallowing therapy.				
	Nutritional counseling.				
	Occupational therapy.				
	Aid supply (supplying testing and fitting of aids).				

TABLE I	I.—	-Lear	ning	points	for	treating	PP	sequelae.

• PP sequelae are not uncommon and can cause long-term complications;

• PU and nerve lesions are particularly common;

• therapeutic measures should be implemented as early as possible.

So far, early physiotherapy mobilization has been recommended to prevent muscles weakness and limit further sequelae potentially due to PP.⁴⁴ Table II summarizes the authors' treatment recommendations for prone positioningassociated sequelae. As short-term sequelae are seldomly relevant for follow-up and rehabilitation, this review only mentions them if a study evaluated them in addition to relevant long-term sequelae.

Limitations of the study

The limitations of this review are mostly related to the heterogeneity of the studies regarding [such aspects as] patient characteristics, study design, methods, and variety of PPV long term consequences. Most of the studies lack a detailed description of their methods/criteria. The long-term sequelae of PPV that we extracted from the included studies are not always based on guidelines, but PPV sequelae are still difficult to assess accurately, both in grading them but also in identifying them accurately. We included some case reports to obtain more comprehensive information, thus further adding to the heterogeneity of the material. However, our aim was to maximize the number of studies addressing long-term effects of PPV. However, when interpreting the results, the moderate to poor methodological quality of the included studies must be taken into account. In addition, any risk of bias in the included studies was disregarded. Further limitations of the study include the following: the search may not be comprehensive because no controlled vocabulary such as MeSH was used in the search strategies, the review was not registered, and a protocol was not prepared. The study might have a language bias as only papers written in English were included in the analysis. None of the studies refer to the role of PPV long-term effects in rehabilitation, so that only indirect conclusions can be drawn. This review is the first to discuss the influence of PP-associated sequelae on the course of rehabilitation.

Conclusions

Complications due to prone position ventilation should be monitored at each stage of the treatment by the supervising staff. In the follow-up, special attention should be paid to PP associated sequelae in physical examinations. PP associated sequelae can influence the course of rehabilitation and play an important role in diagnosis, treatment and therapeutic measures.

References

1. Guérin C, Reignier J, Richard JC, Beuret P, Gacouin A, Boulain T, *et al.*; PROSEVA Study Group. Prone positioning in severe acute respiratory distress syndrome. N Engl J Med 2013;368:2159–68.

2. Guérin C, Beuret P, Constantin JM, Bellani G, Garcia-Olivares P, Roca O, *et al.*; investigators of the APRONET Study Group, the REVA Network, the Réseau recherche de la Société Française d'Anesthésie-Réanimation (SFAR-recherche) and the ESICM Trials Group. A prospective international observational prevalence study on prone positioning of ARDS patients: the APRONET (ARDS Prone Position Network) study. Intensive Care Med 2018;44:22–37.

3. Rawal G, Yadav S, Kumar R. Acute Respiratory Distress Syndrome: An Update and Review. J Transl Int Med 2018;6:74–7.

4. Xu Z, Shi L, Wang Y, Zhang J, Huang L, Zhang C, *et al.* Pathological findings of COVID-19 associated with acute respiratory distress syndrome. Lancet Respir Med 2020;8:420–2.

5. Rothan HA, Byrareddy SN. The epidemiology and pathogenesis of coronavirus disease (COVID-19) outbreak. J Autoimmun 2020;109:102433.

6. Le MQ, Rosales R, Shapiro LT, Huang LY. The Down Side of Prone Positioning: The Case of a Coronavirus 2019 Survivor. Am J Phys Med Rehabil 2020;99:870–2.

7. Elmer N, Liebl ME, Schwedtke C, Drebinger D, Reißhauer A. [Acute rehabilitation after COVID-19 infection : A selected case series]. Z Rheumatol 2022;81:386–92. [German].

8. Koulouras V, Papathanakos G, Papathanasiou A, Nakos G. Efficacy of prone position in acute respiratory distress syndrome patients: A pathophysiology-based review. World J Crit Care Med 2016;5:121–36.

9. Langer T, Brioni M, Guzzardella A, Carlesso E, Cabrini L, Castelli G, *et al.*; PRONA-COVID Group. Prone position in intubated, mechanically ventilated patients with COVID-19: a multi-centric study of more than 1000 patients. Crit Care 2021;25:128.

10. Kallet RH. A Comprehensive Review of Prone Position in ARDS. Respir Care 2015;60:1660–87.

11. Arbeitsgemeinschaft der Wissenschaftlichen Medizinischen Fachgesellschaften (AWMF). S3-Leitlinie – Empfehlungen zur stationären Therapie von Patienten mit COVID-19 [11th Working Group of Scientific Medical Societies (AWMF). S3 guideline - recommendations for inpatient treatment of patients with COVID-19]. AWMF Online; 2022 [Internet]. Available from: https://www.awmf.org/uploads/tx_szleitlinien/113-001LG1_S3_Empfehlungen-zur-stationaeren-Therapie-von-Patienten mit-COVID-19_2021-10_1.pdf [cited 2022, Nov 17].

12. Bellani G, Laffey JG, Pham T, Fan E, Brochard L, Esteban A, *et al.*; LUNG SAFE Investigators; ESICM Trials Group. Epidemiology, Patterns of Care, and Mortality for Patients With Acute Respiratory Distress Syndrome in Intensive Care Units in 50 Countries. JAMA 2016;315:788–800.

13. Scholten EL, Beitler JR, Prisk GK, Malhotra A. Treatment of ARDS with prone positioning. Chest 2017;151:215–24.

14. Xu Q, Wang T, Qin X, Jie Y, Zha L, Lu W. Early awake prone position combined with high-flow nasal oxygen therapy in severe COVID-19: a case series. Crit Care 2020;24:250.

15. Lucchini A, Bambi S, Mattiussi E, Elli S, Villa L, Bondi H, *et al.* Prone Position in Acute Respiratory Distress Syndrome Patients: A Retrospective Analysis of Complications. Dimens Crit Care Nurs 2020;39:39–46.

16. Ibarra G, Rivera A, Fernandez-Ibarburu B, Lorca-García C, Garcia-

17. Binda F, Galazzi A, Marelli F, Gambazza S, Villa L, Vinci E, *et al.* Complications of prone positioning in patients with COVID-19: A cross-sectional study. Intensive Crit Care Nurs 2021;67:103088.

18. Team V, Team L, Jones A, Teede H, Weller CD. Pressure Injury Prevention in COVID-19 Patients With Acute Respiratory Distress Syndrome. Front Med (Lausanne) 2021;7:558696.

19. Dirkes S, Dickinson S, Havey R, O'brien D. Prone positioning: is it safe and effective? Crit Care Nurs Q 2012;35:64–75.

20. Mora-Arteaga JA, Bernal-Ramírez OJ, Rodríguez SJ. The effects of prone position ventilation in patients with acute respiratory distress syndrome. A systematic review and metaanalysis. Med Intensiva 2015;39:359–72.

21. Lucchini A, Russotto V, Barreca N, Villa M, Casartelli G, Marcolin Y, *et al.* Short and long-term complications due to standard and extended prone position cycles in CoViD-19 patients. Intensive Crit Care Nurs 2022;69:103158.

22. PRISMA statement. PRISMA; 2020 [Internet]. Available from: www.prisma-statement.org [cited 2022, Nov 17].

23. AlMutiri AM, Alsulaimani S, Sabbagh AJ, Bajunaid KM, Tashkandi WA, Baeesa SS. Cervical Spinal Cord Injury During Prone Position Ventilation in the COVID-19 Pandemic. Cureus 2021;13:e18958.

24. Bein T, Sabel K, Scherer A, Papp-Jambor C, Hekler M, Dubb R, *et al.* [Comparison of incomplete (135 degrees) and complete prone position (180 degrees) in patients with acute respiratory distress syndrome. Results of a prospective, randomised trial]. Anaesthesist 2004;53:1054–60. [German].

25. Bellinghausen AL, LaBuzetta JN, Chu F, Novelli F, Rodelo AR, Owens RL. Lessons from an ICU recovery clinic: two cases of meralgia paresthetica after prone positioning to treat COVID-19-associated ARDS and modification of unit practices. Crit Care 2020;24:580.

26. Brugliera L, Filippi M, Del Carro U, Butera C, Bianchi F, Castellazzi P, *et al*. Nerve Compression Injuries After Prolonged Prone Position Ventilation in Patients With SARS-CoV-2: A Case Series. Arch Phys Med Rehabil 2021;102:359–62.

27. Burdet L, Liaudet L, Schaller MD, Broccard AF. Bilateral breast necrosis after prone position ventilation. Intensive Care Med 2001;27:1435.

28. Challoner T, Vesel T, Dosanjh A, Kok K. The risk of pressure ulcers in a proned COVID population. Surgeon 2022;20:e144–8.

29. Chan MC, Hsu JY, Liu HH, Lee YL, Pong SC, Chang LY, *et al.* Effects of prone position on inflammatory markers in patients with ARDS due to community-acquired pneumonia. J Formos Med Assoc 2007;106:708–16.

30. Chang LG, Zar S, Seidel B, Kurra A, Gitkind A. COVID-19 Proned Ventilation and Its Possible Association With Foot Drop: A Case Series. Cureus 2021;13:e14374.

31. Chiumello D, Cressoni M, Racagni M, Landi L, Li Bassi G, Polli F, *et al.* Effects of thoraco-pelvic supports during prone position in patients with acute lung injury/acute respiratory distress syndrome: a physiological study. Crit Care 2006;10:R87.

32. Chiumello D, Taccone P, Berto V, Marino A, Migliara G, Lazzerini M, *et al.* Long-term outcomes in survivors of acute respiratory distress syndrome ventilated in supine or prone position. Intensive Care Med 2012;38:221–9.

33. Conlon C, Slovacek C, Jalalabadi F, Winocour S, Olorunnipa O. Full-Thickness Facial Pressure Injury and Buried Dentition from Prone Positioning in a Patient with COVID-19. Adv Skin Wound Care 2021;34:1–3.

34. Davidson TA, Caldwell ES, Curtis JR, Hudson LD, Steinberg KP. Reduced quality of life in survivors of acute respiratory distress syndrome compared with critically ill control patients. JAMA 1999;281:354–60.

35. Decavel P, Nahmias O, Petit C, Tatu L. Lower Cranial Nerve Palsies in the COVID-19 Pandemic: A 10-Case Series of Intensive Care Unit Patients. Eur Neurol 2022;85:136–9.

36. Douglas IS, Rosenthal CA, Swanson DD, Hiller T, Oakes J, Bach J, *et al.* Safety and Outcomes of Prolonged Usual Care Prone Position Mechanical Ventilation to Treat Acute Coronavirus Disease 2019 Hypoxemic Respiratory Failure. Crit Care Med 2021;49:490–502.

37. Dudek NL, Buenger UR, Trudel G. Bilateral anterior superior iliac spine pressure ulcers: a case report. Arch Phys Med Rehabil 2002;83:1459–61.

38. Gattinoni L, Tognoni G, Pesenti A, Taccone P, Mascheroni D, Labarta V, *et al.*; Prone-Supine Study Group. Effect of prone positioning on the survival of patients with acute respiratory failure. N Engl J Med 2001;345:568–73.

39. Girard R, Baboi L, Ayzac L, Richard JC, Guérin C; Proseva trial group. The impact of patient positioning on pressure ulcers in patients with severe ARDS: results from a multicentre randomised controlled trial on prone positioning. Intensive Care Med 2014;40:397–403.

40. Gleissman H, Forsgren A, Andersson E, Lindqvist E, Lipka Falck A, Cronhjort M, *et al.* Prone positioning in mechanically ventilated patients with severe acute respiratory distress syndrome and coronavirus disease 2019. Acta Anaesthesiol Scand 2021;65:360–3.

41. Goettler CE, Pryor JP, Reilly PM. Brachial plexopathy after prone positioning. Crit Care 2002;6:540–2.

42. Grant GP, Szirth BC, Bennett HL, Huang SS, Thaker RS, Heary RF, *et al.* Effects of prone and reverse trendelenburg positioning on ocular parameters. Anesthesiology 2010;112:57–65.

43. Guerin C, Gaillard S, Lemasson S, Ayzac L, Girard R, Beuret P, *et al.* Effects of systematic prone positioning in hypoxemic acute respiratory failure: a randomized controlled trial. JAMA 2004;292:2379–87.

44. Jové Ponseti E, Villarrasa Millán A, Ortiz Chinchilla D. [Analysis of complications of prone position in acute respiratory distress syndrome: quality standard, incidence and related factors]. Enferm Intensiva 2017;28:125–34. [Spanish].

45. Juhl CS, Ballegaard M, Bestle MH, Tfelt-Hansen P. Meralgia Paresthetica after Prone Positioning Ventilation in the Intensive Care Unit. Case Rep Crit Care 2016;2016:7263201.

46. Kappel C, Piticaru J, Jones G, Goucher G, Cheon P, Fischer M, *et al.* A case of possible Fournier's gangrene associated with proning in COVID-19 ARDS. Can J Anaesth 2020;67:1697–8.

47. Khan F, Fistler CR, Mixell J, Caplan R, Vest MT. Community Experience With Acute Respiratory Distress Syndrome in the Prone Position. Crit Care Explor 2019;1:e0068.

48. Kiekens C, Boldrini P, Andreoli A, Avesani R, Gamna F, Grandi M, *et al.* Rehabilitation and respiratory management in the acute and early post-acute phase. "Instant paper from the field" on rehabilitation answers to the COVID-19 emergency. Eur J Phys Rehabil Med 2020;56:323–6.

49. Kim RS, Mullins K. Preventing Facial Pressure Ulcers in Acute Respiratory Distress Syndrome (ARDS). J Wound Ostomy Continence Nurs 2016;43:427–9.

50. King-Robson J, Bates E, Sokolov E, Hadden RD. Prone position plexopathy: an avoidable complication of prone positioning for COV-ID-19 pneumonitis? BMJ Case Rep 2022;15:e243798.

51. Léonet S, Fontaine C, Moraine JJ, Vincent JL. Prone positioning in acute respiratory failure: survey of Belgian ICU nurses. Intensive Care Med 2002;28:576–80.

52. Leuzinger-Dias M, Lima-Fontes M, Oliveira-Ferreira C, Camisa E, Sousa C, Rocha-Sousa A, *et al.* Prone Positioning Covid-19 Patients: A Double-Edged Sword-A Case Report of a Devastating Ocular Complication. Ophthalmol Ther 2021;10:691–7.

53. L'Her E, Renault A, Oger E, Robaux MA, Boles JM. A prospective survey of early 12-h prone positioning effects in patients with the acute respiratory distress syndrome. Intensive Care Med 2002;28:570–5.

54. Malik GR, Wolfe AR, Soriano R, Rydberg L, Wolfe LF, Deshmukh S, *et al.* Injury-prone: peripheral nerve injuries associated with prone positioning for COVID-19-related acute respiratory distress syndrome. Br J Anaesth 2020;125:e478–80.

55. Mancebo J, Fernández R, Blanch L, Rialp G, Gordo F, Ferrer M, *et al.* A multicenter trial of prolonged prone ventilation in severe acute respiratory distress syndrome. Am J Respir Crit Care Med 2006;173:1233–9.

56. Marinelli L, Mori L, Avanti C, Cotellessa F, Fabbri S, Schenone C, *et al.* Meralgia Paraesthetica after Prone Position Ventilation in a Patient with COVID-19. Eur J Case Rep Intern Med 2020;7:002039.

57. Martínez Campayo N, Bugallo Sanz JI, Mosquera Fajardo I. Symmetric chest pressure ulcers, consequence of prone position ventilation in a patient with COVID-19. J Eur Acad Dermatol Venereol 2020;34:e672–3.

58. Mayr F, Asher N, Scanlan K, Butcher B. Bilateral blindness after prone positioning for acute respiratory distress syndrome. Crit Care Med 2016;44:563.

59. Miller C, O'Sullivan J, Jeffrey J, Power D. Brachial Plexus Neuropathies During the COVID-19 Pandemic: A Retrospective Case Series of 15 Patients in Critical Care. Phys Ther 2021;101:191.

60. Perrillat A, Foletti JM, Lacagne AS, Guyot L, Graillon N. Facial pressure ulcers in COVID-19 patients undergoing prone positioning: how to prevent an underestimated epidemic? J Stomatol Oral Maxillofac Surg 2020;121:442–4.

61. Panchabhai TS, Bandyopadhyay D, Kapoor A, Akindipe O, Lane C, Krishnan S. Acute ischemic optic neuropathy with extended prone position ventilation in a lung transplant recipient. Int J Crit Illn Inj Sci 2016;6:45–7.

62. Ramondetta A, Ribero S, Costi S, Dapavo P. Pression-induced facial ulcers by prone position for COVID-19 mechanical ventilation. Dermatol Ther 2020;33:e13748.

63. Ravella KC, Redondo ML, Mejia A, Gonzalez MH. Median Nerve Mononeuropathy and Meralgia Paresthetica After Prone Positioning in a Patient with COVID-19 ARDS: A Case Report. JBJS Case Connect 2021;11.

64. Rodríguez-Huerta MD, Díez-Fernández A, Rodríguez-Alonso MJ, Robles-González M, Martín-Rodríguez M, González-García A. Nursing care and prevalence of adverse events in prone position: characteristics of mechanically ventilated patients with severe SARS-CoV-2 pulmonary infection. Nurs Crit Care 2022;27:493–500.

65. Rrapi R, Chand S, Lo JA, Gabel CK, Song S, Holcomb Z, *et al.* The significance of pressure injuries and purpura in COVID-19 patients hospitalized at a large urban academic medical center: A retrospective cohort study. J Am Acad Dermatol 2021;85:462–4.

66. Sahoo JN, Gurjar M, Mohanty K, Majhi K, Sradhanjali G. Prone ventilation in H1N1 virus-associated severe acute respiratory distress syndrome: A case series. Int J Crit Illn Inj Sci 2019;9:182–6.

67. Sánchez-Soblechero A, García CA, Sáez Ansotegui A, Fernández-Lorente J, Catalina-Álvarez I, Grandas F, *et al.* Upper trunk brachial plexopathy as a consequence of prone positioning due to SARS-CoV-2 acute respiratory distress syndrome. Muscle Nerve 2020;62:E76–8.

68. Saran S, Gurjar M, Kanaujia V, Ghosh PS, Gupta A, Mishra P, *et al.* Effect of Prone Positioning on Intraocular Pressure in Patients With Acute Respiratory Distress Syndrome. Crit Care Med 2019;47:e761–6.

69. Shearer SC, Parsa KM, Newark A, Peesay T, Walsh AR, Fernandez S, *et al.* Facial Pressure Injuries from Prone Positioning in the COVID-19 Era. Laryngoscope 2021;131:E2139–42.

70. Taccone P, Pesenti A, Latini R, Polli F, Vagginelli F, Mietto C, *et al.*; Prone-Supine II Study Group. Prone positioning in patients with moderate and severe acute respiratory distress syndrome: a randomized controlled trial. JAMA 2009;302:1977–84.

71. Terlemez R, Özekli Mısırlıoğlu T, Palamar D, Okutan D, Akgün K. Bilateral foot drop after COVID-19-related acute respiratory distress syndrome: A case report. Turk J Phys Med Rehabil 2021;67:378–81.

72. Trejo-Gabriel-Galan JM, Perea-Rodriguez ME, Aicua-Rapun I, Martinez-Barrio E. Lower Cranial Nerves Paralysis Following Prone-Position Mechanical Ventilation. Crit Care Med 2017;45:e865–6.

73. Willems MC, Voets AJ, Welten RJ. Two unusual complications of prone-dependency in severe ARDS. Intensive Care Med 1998;24:276–7.

74. Zhou L, Siao P. Lateral femoral cutaneous neuropathy caused by prone positioning to treat COVID-19-associated acute respiratory distress syndrome. Muscle Nerve 2021;63:E50–2.

75. Zingarelli EM, Ghiglione M, Pesce M, Orejuela I, Scarrone S, Panizza R. Facial Pressure Ulcers in a COVID-19 50-year-old Female Intubated Patient. Indian J Plast Surg 2020;53:144–6.

76. Hahn JM. Dekubitus [Decubitus]. In: Hahn JM, editor. Checkliste Innere Medizin [Internal medicine checklist]. Leipzig: Georg Thieme Verlag; 2018.

77. Edsberg LE, Black JM, Goldberg M, McNichol L, Moore L, Sieggreen M. Revised National Pressure Ulcer Advisory Panel Pressure Injury Staging System: Revised Pressure Injury Staging System. J Wound Ostomy Continence Nurs 2016;43:585–97.

78. Poage C, Roth C, Scott B. Peroneal nerve palsy: evaluation and management. J Am Acad Orthop Surg 2016;24:1–10.

79. Gehlen W, Delank HW. Meralgia paraesthetica [Paraesthetic meralgia]. In: Gehlen W, Delank HW, editors. Neurologie [Neurology]. Leipzig: Georg Thieme Verlag; 2010.

80. Majmundar N, Shastri D, Assina R, Goldstein I. Meralgia paresthetica following prone position in posterior lumbar spinal surgery: case series and review of the literature. Interdiscip Neurosurg 2016;8.

81. Brooks NP, Strayer AL. Form S-36. In: Brooks NP, Strayer AL, editors. Spine Surgery in an Aging Population. First Edition. Leipzig: Thieme Medical Publishers, Inc.; 2019.

82. Herridge MS, Cheung AM, Tansey CM, Matte-Martyn A, Diaz-Granados N, Al-Saidi F, *et al.*; Canadian Critical Care Trials Group. Oneyear outcomes in survivors of the acute respiratory distress syndrome. N Engl J Med 2003;348:683–93.

83. Sanghi P, Malik M, Hossain IT, Manzouri B. Ocular complications in the prone position in the critical care setting: the COVID-19 pandemic. J Intensive Care Med 2021;36:361–72.

84. Lang GE. Subkonjunktivale Hämorrhagien (Hyposphagma) [Subconjunctival hemorrhages (hyposphagma)]. In: Suttorp N, Möckel M, Siegmund B, Dietel M, editors. Harrisons Innere Medizin [Harrison's Internal Medicine]. Leipzig: ABW Verlag; 2020.

85. Kwee MM, Ho YH, Rozen WM. The prone position during surgery and its complications: a systematic review and evidence-based guide-lines. Int Surg 2015;100:292–303.

86. Hearne BJ, Hearne EG, Montgomery H, Lightman SL. Eye care in the intensive care unit. J Intensive Care Soc 2018;19:345–50.

87. Machiele R, Motlagh M, Patel BC. Intraocular Pressure. Treasure Island, FL: StatPearls Publishing; 2020.

88. Striebel HW. Intrakranieller Druck [Intracranial pressure]. In: Striebel HW, editor. Anästhesie Intensivmedizin Notfallmedizin [Anesthesia Intensive Care Medicine Emergency Medicine]. Leipzig: Georg Thieme Verlag; 2020.

89. Braga IA, Brito CS, Filho AD, Filho PP, Ribas RM. Pressure ulcer as a reservoir of multiresistant Gram-negative bacilli: risk factors for colonization and development of bacteremia. Braz J Infect Dis 2017;21:171–5.

90. World Health Organization. Rehabilitation in health systems. Geneva: World Health Organization; 2017.

Conflicts of interest.—The authors certify that there is no conflict of interest with any financial organization regarding the material discussed in the manuscript. *Funding.*—This study received financial support from the Open Access Publication Fund of Charité – Universitätsmedizin Berlin and the German Research Foundation (DFG).

Authors' contributions.-Nancy Elmer, Max E. Liebl and Clarissa Vockeroth have given substantial contributions to study design and conception, Nancy

Elmer, Max E. Liebl and Clarissa Vockeroth to database searching and data screening, Nancy Elmer, Max E. Liebl and Clarissa Vockeroth to data extraction, synthesis and interpretation, and manuscript writing, Katharina Brehm and Anett Reißhauer to manuscript critical revision, Max E. Liebl and Anett Reißhauer to study supervision, Nancy Elmer to study submission, Nancy Elmer, Max E. Liebl, Katharina Brehm, Clarissa Vockeroth and Anett Reißhauer meet the 4 criteria of the ICMJE for authorship. All authors read and approved the final version of the manuscript.

History.—Article first published online: November 28, 2022. - Manuscript accepted: November 15, 2022. - Manuscript revised: October 24, 2022. - Manuscript received: March 21, 2022.

Supplementary data .-- For supplementary materials, please see the HTML version of this article at www.minervamedica.it